



Therapeutic approach to patients with severe aortic stenosis undergoing orthopedic traumatological surgery

Abordaje terapéutico de los pacientes con estenosis aórtica grave sometidos a cirugía traumatológica ortopédica

Manuel Muñoz-García,^{a,*} Ricardo Rivera López,^a Rocío Parrilla Linares,^a José Manuel Romero León,^b Joaquín Sánchez Gila,^a and Eduardo Molina Navarro^a

^a Servicio de Cardiología, Hospital Universitario Virgen de las Nieves, Granada, Spain

^b Servicio de Medicina Interna, Sección de Neurotraumatología y Rehabilitación, Hospital Universitario Virgen de las Nieves, Granada, Spain

To the Editor,

The perioperative risk associated with aortic stenosis during noncardiac surgery (NCS) depends on the presence of symptoms, the severity of aortic stenosis, concomitant cardiovascular diseases, and the risk associated with noncardiac comorbidity. Severe symptomatic aortic stenosis is a major risk factor for postoperative heart failure and a predictor of 30-day and long-term mortality after noncardiac surgery; therefore, an appropriate perioperative strategy is essential in patients undergoing intermediate- or high-risk noncardiac surgery.^{1,2} Hip and vertebral fractures, which are highly prevalent in the elderly population, are usually due to accidental falls and considered intermediate-risk interventions.³ Nonetheless, these patients are characterized by their advanced age and the presence of concomitant diseases, which increases their surgical risk. In this context, the management of aortic stenosis is associated with reduced morbidity and mortality rates in patients undergoing intermediate or high-risk noncardiac surgery.^{4,5} The perioperative management of patients with severe symptomatic aortic stenosis requiring uncertain trauma surgery is challenging.

We present a series of 4 consecutive patients with a past medical history of severe symptomatic aortic stenosis with a trauma emergency, 3 of them due to hip fracture and 1 due to vertebral fracture, all after accidental falls, in whom perioperative management of aortic stenosis was optimized by transcatheter aortic valve implantation (TAVI). The study was conducted following the ethical principles for medical research of the Declaration of Helsinki and was approved by the ethics committee of our center. **Table 1** lists the patients' baseline characteristics. Two of the patients were octogenarians and the other 2 were nonagenarians, with a high comorbidity index (Charlson \geq 7), severe aortic stenosis, and in New York Heart Association functional class II-III. Initially, we evaluated the risk associated with the surgical intervention required, and we considered it to be intermediate-high risk. Regarding waiting time, we considered the procedures to be a priority, which needed to be performed as soon as possible. In this context, we evaluated the patients' clinical risk, the presence of symptomatic aortic stenosis with echocardiographic repercussions (decreased left ventricular ejection fraction or pulmonary hypertension), and comorbidity, and considered aortic valve replacement as a high-risk procedure. Furthermore, we analyzed the patients' quality of life and observed

that they could all undertake most activities of daily living, with acceptable mobility. The Heart and Outer Teams both made their assessment and decided to optimize the perioperative period of noncardiac surgery by definitively treating aortic stenosis through TAVI, which was accepted by the patients and their families. All patients underwent previous anatomical studies (echocardiography, angiography, computed tomography, or 3-dimensional transesophageal echocardiography). We selected transfemoral access, opting for the unaffected lower limb in the case of hip fracture, with extra radial access support, due to the presence of a certain external rotation and shortening of the affected limb. The implanted valve was self-expandable according to the experience of the center and availability.

We successfully performed TAVI, with a median of 3 days, and only 1 complication, an acute anterior myocardial infarction due to embolization during implantation, which was resolved by direct stenting of the left anterior descending coronary artery. We performed the orthopedic trauma surgery during admission, between 2 and 3 days after TAVI, without any cardiac complications being reported during or after the intervention, with good tolerance to blood volume and favorable clinical and hemodynamic parameters.

In our series of patients with various degrees of surgical risk and a need for intermediate-high risk noncardiac surgery with priority status, we opted for definitive treatment through TAVI, after establishing inter- and multidisciplinary consensus between an Outer Team and the Heart Team. To date, the approach has been the strict control of blood volume or performing aortic valvuloplasty as a bridge therapy. However, after the consolidation of TAVI, it can be considered an appropriate therapeutic option to facilitate perioperative treatment and reduce mortality.

Based on our results and the clinical outcomes of the patients in our series, as well as the European clinical guidelines,³ we developed an algorithm to evaluate perioperative management (**figure 1**). The risk of noncardiac surgery must be assessed and stratified as low, intermediate, or high. Furthermore, the Outer Team must establish the waiting time for surgery, categorizing it as emergent, urgent, elective prioritized, or elective. Subsequently, the heart team must evaluate the risk of aortic stenosis based on severity,

* Corresponding author.

E-mail address: victormanug@hotmail.com (M. Muñoz García).

Online 28 May 2024.

2604-7322 / © 2024 Sociedad Española de Cardiología. Published by Permanyer Publications. This is an open access journal under the CC BY-NC-ND 4.0 license.

Table 1. Patients' clinical, biochemical, and echocardiographic characteristics, and clinical events

Variables	1	2	3	4
Age, years	89	94	80	91
Sex	Male	Female	Male	Female
STS Score (%)	9.89	6.23	2.18	10.73
Charlson Index	12	7	8	8
PROFUND Index	11	9	3	8
Activities of daily living	Independent (lives alone)	Partial (walks alone + caregiver)	Independent (lives alone)	Partial (walks with cane + caregiver)
Cognitive status	Normal	Normal	Normal	Normal
Coronary heart disease	Yes	No	No	No
Clinical event	Right petrochanteric femur fracture	Left petrochanteric femur fracture	Vertebral fracture	Left intertrochanteric and distal radius and left styloid apophysis fracture
Cardiovascular symptoms	FC II dyspnea	FC II-III dyspnea	FC II dyspnea	FC III dyspnea
BNP/NT-proBNP pre-TAVI (pg/mL)	938 / NA	320 / 1130	NA / 2235	935 / 4951
BNP/NT-proBNP post-TAVI (pg/mL)	536 / NA	96 / 638	NA / 698	406 / 1066
Hb pre-TAVI (g/dL)	9.8	8.8	10.8	11.2
Hb post-TAVI (g/dL)	9.1	11.7	9.9	9.8
Creatinine pre-TAVI (mg/dL)	2.39	1.59	0.84	1.79
Creatinine post-TAVI (mg/dL)	2.12	2.43	1.15	2.1
High creatinine (mg/dL)	1.71	1.23	1.34	1.5
Red blood cell transfusion	After surgery	After TAVI	After surgery	After TAVI and surgery
<i>Echocardiographic parameters</i>				
Peak gradient (mmHg)	69	84	51	66
Mean gradient (mmHg)	47	52	34	42
Area (cm ²)	0.8	0.68	0.88	0.64
AR	None	Moderate	None	None
LVEF (%)	60	61	55	60
sPAP (mmHg)	36	40	32	80
<i>Anatomic parameters of the aortic annulus (CT and 3D-TEE)</i>				
Perimeter (mm)	70	66	83.7	73
Area (mm ²)	380	336	540	389
Annular diameter (mm)	21.5	20.7	26.6	22.7
Days event-TAVI	3	3	2	3
Permanent pacemaker	Yes	No	No	No
TAVI access	Transfemoral	Transfemoral	Transfemoral	Transfemoral
Transcatheter closure	Double ProGlide	Double ProGlide	Double ProGlide	Double ProGlide
Type of valve	Accurate Neo 2 S	Evolut Pro + 26 mm	Evolut Pro 34 mm	Accurate Neo 2 S
<i>Echocardiographic parameters post-TAVI</i>				
Peak gradient (mmHg)	18	12	7	26
Mean gradient (mmHg)	11	7	4	13

(Continues)

Table 1. Patients' clinical, biochemical, and echocardiographic characteristics, and clinical events (*continued*)

Variables	1	2	3	4
AR	None	None	None	None
LVEF (%)	63	52	53	65
sPAP (mmHg)	NA	32	28	74
Days TAVI-surgery	2	3	2	3
Events				
Heart failure	No	No	No	No
Myocardial infarction	No	Yes, during TAVI	No	No
Vascular complications	No	No	No	No
Stroke	No	No	No	No
De novo atrial fibrillation	No	No	No	NA
Ventricular arrhythmias	No	No	No	No
Mortality	No	No	No	No
Cardiovascular mortality	No	No	No	No
Others	UTI	UTI, membranous colitis	UTI	UTI
Antiplatelet/anticoagulant therapy				
Pre-TAVI	Aspirin + clopidogrel	Aspirin	Acenocumarol*	Apixaban
Post-TAVI	Aspirin + LMWH	Aspirin + LMWH	LMWH	LMWH (bemiparin)
Discharge	Aspirin + clopidogrel	Aspirin + clopidogrel	Acenocumarol	Apixaban
Follow-up	Deceased at the 11-month follow-up due to urothelial cancer	Alive at the 19-month follow-up	Alive at the 20-month follow-up	Deceased at the 3-month follow-up due to pneumonia

3D-TEE, 3-dimensional transesophageal echocardiogram; AR, aortic regurgitation; BNP, B-type natriuretic peptide; CT, computed tomography; FC, New York Heart Association functional class; Hb, hemoglobin; LMWH, low molecular weight heparin; LVEF, left ventricular ejection fraction; NA, not applicable; NT-proBNP, N-terminal pro-B-type natriuretic peptide; sPAP, systolic pulmonary artery pressure; STS, Society of Thoracic Surgeons; TAVI, transcatheter aortic valve implantation; UTI, urinary tract infection.

* Oral anticoagulation for pulmonary embolism.

symptoms, and hemodynamic repercussions. Then, the patient's frailty indices⁶ need to be evaluated, supported by their quality of life; in our series, one of the markers that allowed us to make decisions was the extent of dependency and the ability to walk, with or without assistance, and the absence of cognitive impairment. Finally, perioperative TAVI should be considered as the treatment of aortic stenosis if the risk of the transcatheter procedure, including anatomical criteria and the experience of the center, does not entail excessive morbidity and mortality (transfemoral access). We prioritized a bridge therapy such as aortic valvuloplasty in patients requiring emergency surgery because of time constraints, mainly for organizational reasons; nevertheless, TAVI has been reported in patients in cardiogenic shock with encouraging results. In fact, for interventions such as that presented in our series, perhaps definitive treatment (TAVI)—compared with a bridge therapy that also carries risks—can minimize cardiac complications and better address blood volume in surgical interventions requiring transfusions.

Therefore, in our small series, the strategy for treating severe symptomatic aortic stenosis with transfemoral TAVI as a minimally invasive procedure in the perioperative approach of patients requiring intermediate-high risk trauma surgery with priority status, is a safe and feasible approach, without postoperative cardiac complications.

FUNDING

None declared.

ETHICAL CONSIDERATIONS

The present study complies with the criteria of the Declaration of Helsinki and was approved by the ethics committee of our center. Patients signed their informed consent forms for procedures and the use of their data for registration. SAGER guidelines have been followed.

STATEMENT ON THE USE OF ARTIFICIAL INTELLIGENCE

No artificial intelligence has been used.

AUTHORS' CONTRIBUTIONS

M. Muñoz-García: project management, data collection, and manuscript drafting. R. Rivera López, J. Sánchez Gila, and E. Molina Navarro: project management, data interpretation, and supervision. R. Parrilla Linares and J.M. Romero León: data interpretation and

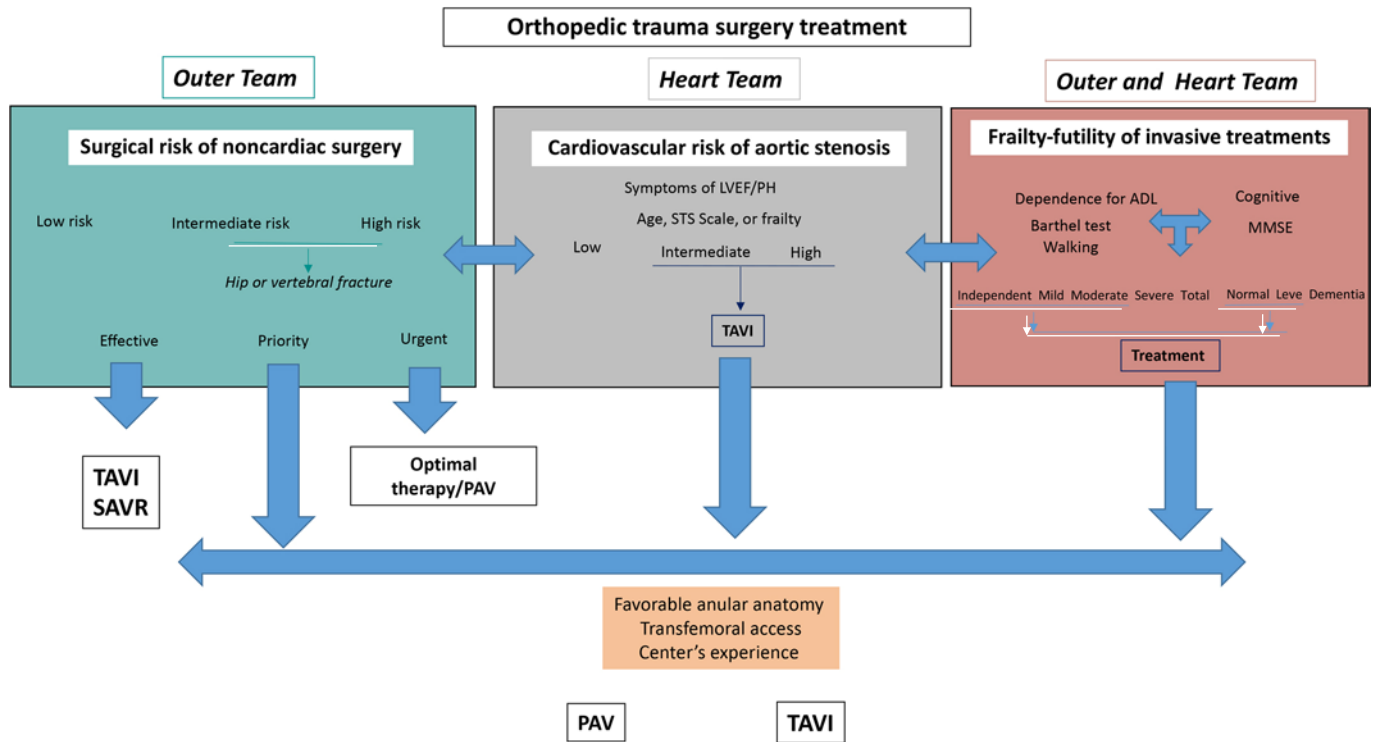

Figure 1. Therapeutic decision-making algorithm in patients with aortic stenosis requiring noncardiac surgery. ADL, activities of daily living; LVEF, left ventricular ejection fraction; MMSE, Mini-Mental State Examination; PAV, percutaneous aortic valvuloplasty; PH, pulmonary hypertension; SAVR, surgical aortic valve replacement; STS, Society of Thoracic Surgeons; TAVI, transcatheter aortic valve implantation.

manuscript review. All authors have substantially contributed to the design, formal analysis, research, and critical review of the study, and given their final approval.

CONFLICTS OF INTEREST

None declared.

REFERENCES

1. Luis SA, Dohaei A, Chandrashekar P, et al. Impact of aortic valve replacement for severe aortic stenosis on perioperative outcomes following major noncardiac surgery. *Mayo Clin Proc.* 2020;95:727-737.

2. Calleja AM, Dommaraju S, Gaddam R, Cha S, Khandheria BK, Chaliki HP. Cardiac risk in patients aged 75 years with asymptomatic, severe aortic stenosis undergoing noncardiac surgery. *Am J Cardiol.* 2010;105:1159-1163.

3. Halvorsen S, Mehilli J, Cassese S, et al. 2022 ESC Guidelines on cardiovascular assessment and management of patients undergoing non-cardiac surgery. *Eur Heart J.* 2023;44:4421.

4. Taniguchi T, Morimoto T, Shiomi H, et al. Elective non-cardiac surgery in patients with severe aortic stenosis – observations from the CURRENT AS Registry. *Circ J.* 2020;84:1173-1182.

5. Okuno T, Yahagi K, Horiuchi Y, et al. The role of transcatheter aortic valve replacement in the patients with severe aortic stenosis requiring major noncardiac surgery. *Cardiovasc Interv Ther.* 2019;34:345-351.

6. Gutiérrez J, Avanzas P, Solla P, Díaz R, Solano JJ, Morís C. Comprehensive geriatric assessment in older patients with severe aortic stenosis: usefulness in detecting problems and planning interventions. *Rev Esp Cardiol.* 2020;73:336-338.