## **REC Interventional Cardiology**

Viana Tejedor A, et al. Edge-to-edge therapy in acute mitral regurgitation. Proposal for a management protocol of the Ischemic Heart Disease and Acute Cardiac Care, Interventional Cardiology, and Cardiovascular Imaging Associations of the Spanish Society of Cardiology. REC Interv Cardiol. 2024. https://doi.org/10.24875/RECICE.M24000464

## **SUPPLEMENTARY DATA**

Figure 1. Fluoroscopy of 2 MitraClip implantation devices in a patient with Impella.



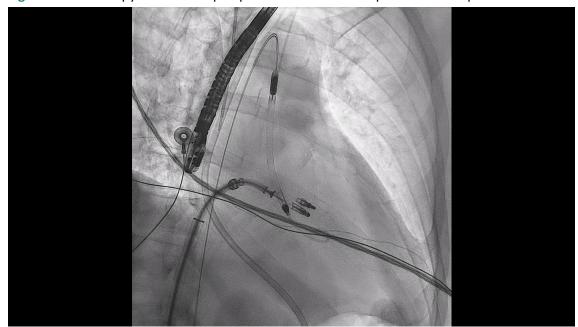

## **REC Interventional Cardiology**

Viana Tejedor A, et al. Edge-to-edge therapy in acute mitral regurgitation. Proposal for a management protocol of the Ischemic Heart Disease and Acute Cardiac Care, Interventional Cardiology, and Cardiovascular Imaging Associations of the Spanish Society of Cardiology. REC Interv Cardiol. 2024. https://doi.org/10.24875/RECICE.M24000464

**Figure 2.** Transesophageal echocardiogram with color Doppler. Intercommissural and left ventricular outflow tract views before and after the implantation of 2 MitraClip devices in a case of acute mitral regurgitation treated with Impella.

